

# 血液検査部門 フォトグラフ

写真1 末梢血液像(MG × 1000)

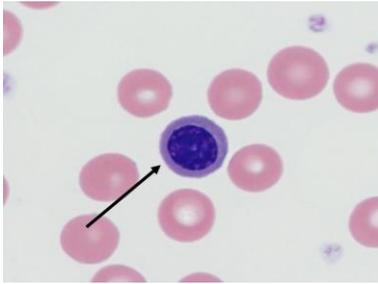

写真2 末梢血液像(MG × 1000)

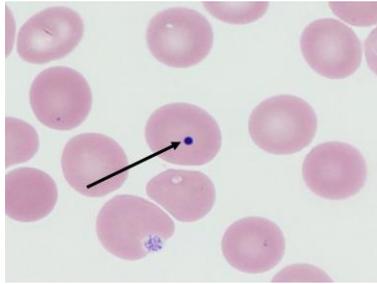

写真3 末梢血液像(MG × 1000)

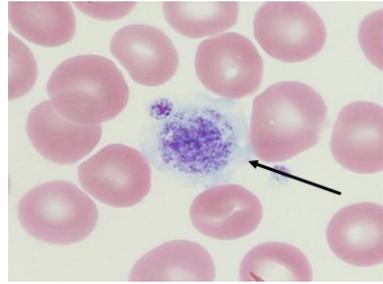

写真4 末梢血液像(MG × 1000)

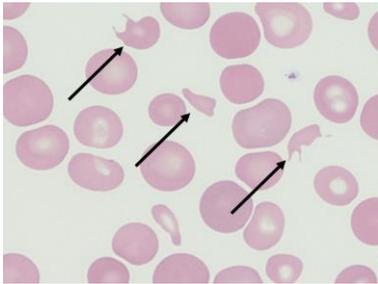

写真5 末梢血液像(MG × 1000)

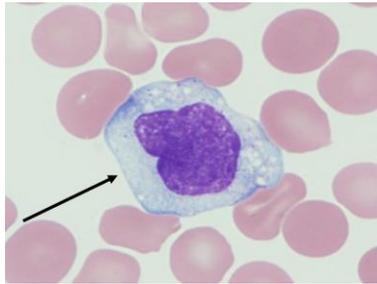

写真6 末梢血液像(MG × 1000)



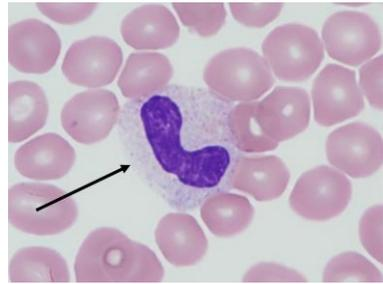

写真7 末梢血液像(MG × 1000)

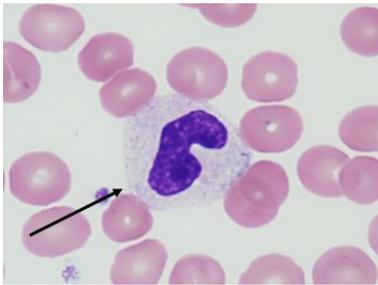

写真8 末梢血液像(MG × 1000)

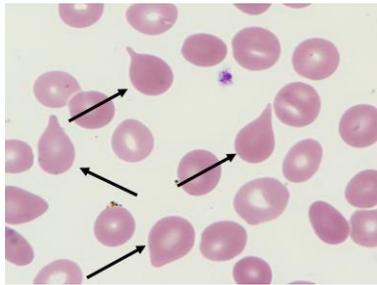

写真9 末梢血液像(MG × 1000)

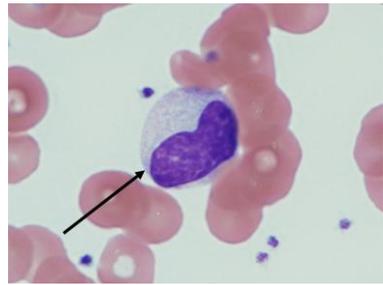

写真10 末梢血液像(MG × 1000)

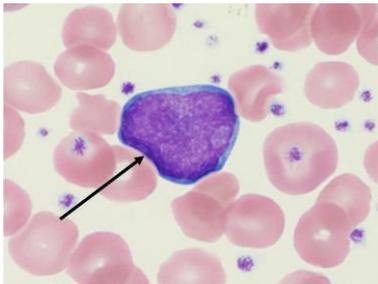

写真11-1 末梢血液像(MG × 1000)

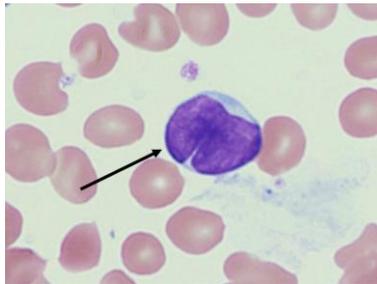

写真11-2 末梢血液像(MG × 1000)

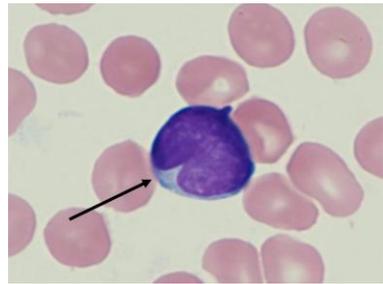

写真12 末梢血液像(MG × 1000)

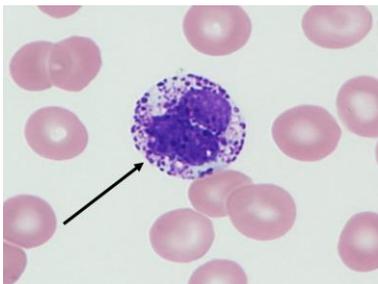

写真13 末梢血液像(pH7.4 MG × 1000)

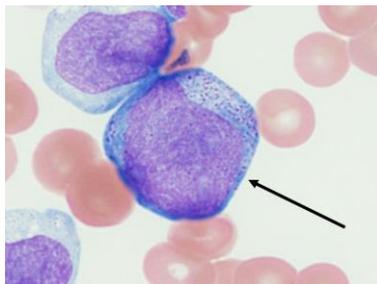

写真14 末梢血液像(MG × 1000)



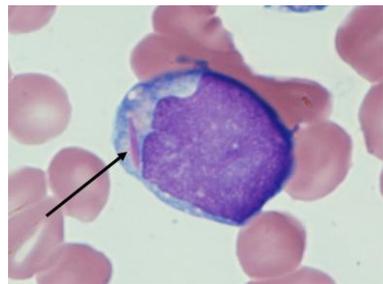

# 血液検査部門 フォトグラフ

写真 15 末梢血液像(MG ×1000)

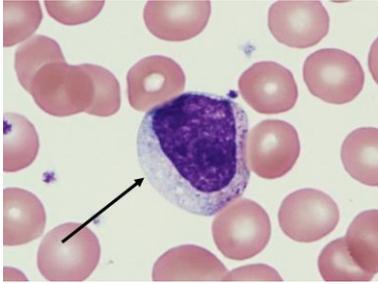

写真 16-1 末梢血液像(MG ×1000)

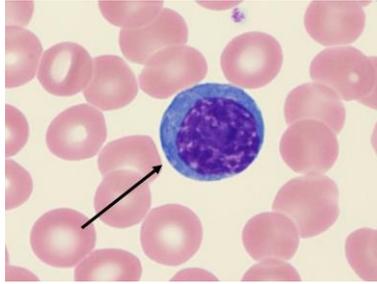

写真 16-2 末梢血液像(MG ×1000)

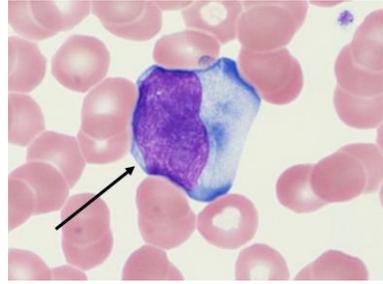

写真 17 末梢血液像(MG ×1000)



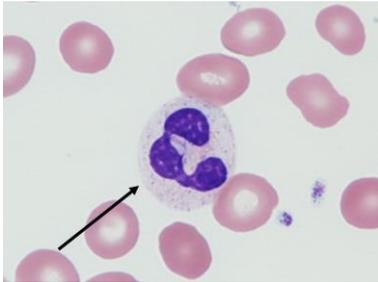

写真 18-1 末梢血液像(MG ×1000)

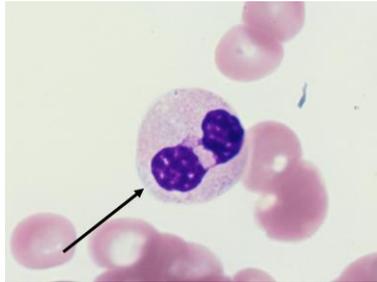

写真 18-2 末梢血液像(MG ×1000)

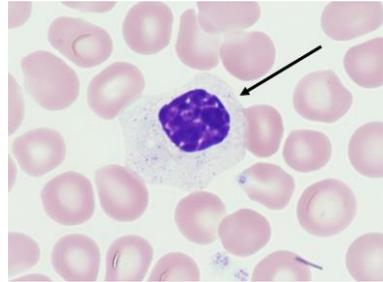

写真 19-1 骨髓像(MG ×1000)

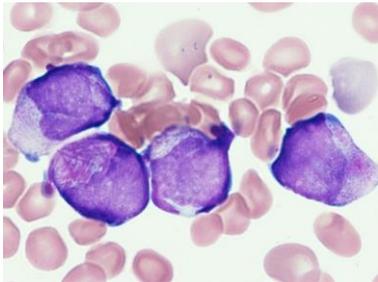

写真 19-2 骨髓像(MG ×1000)

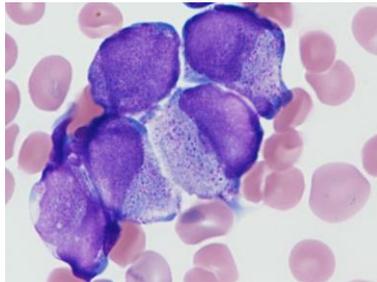

写真 19-3 骨髓像(POD ×400)

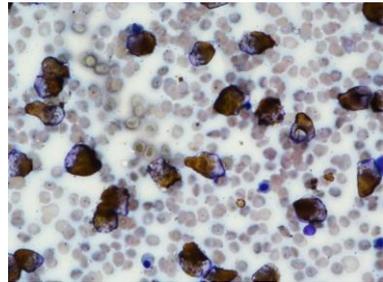

写真 20-1 骨髓像(MG ×400)

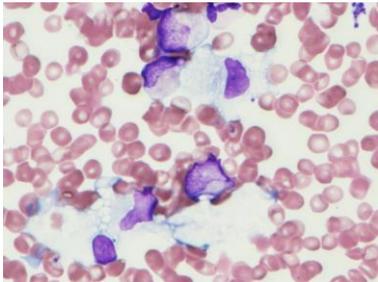

写真 20-2 骨髓像(MG ×1000)

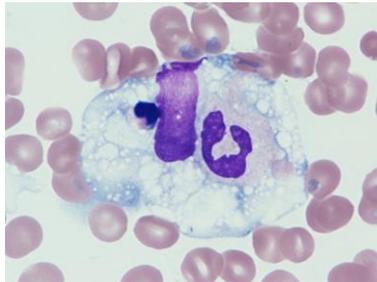

写真 20-3 骨髓像(MG ×1000)

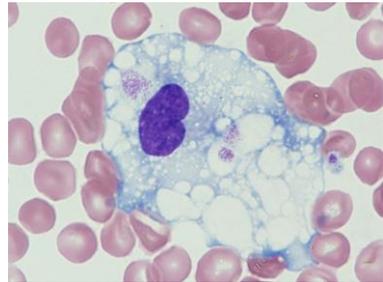

# 一般検査部門 フォトグラフ

設問1 写真A 無染色 400倍



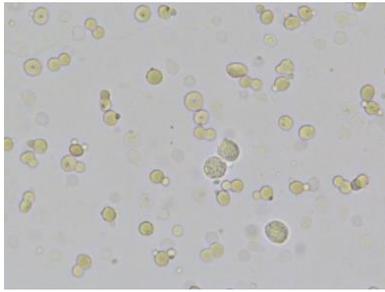

設問1 写真B 無染色 400倍



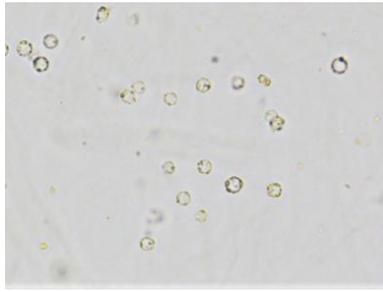

設問2 写真A 無染色 400倍



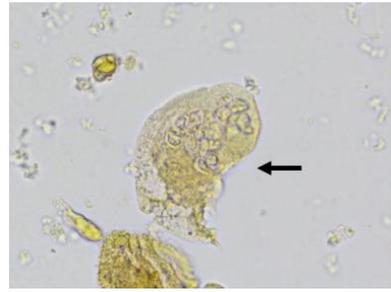

設問2 写真B S染色 400倍



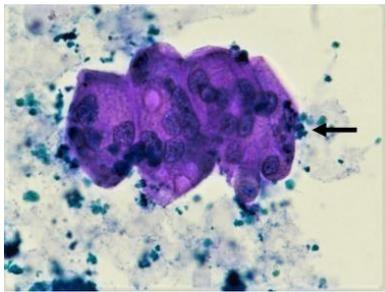

設問3 写真A 無染色 400倍



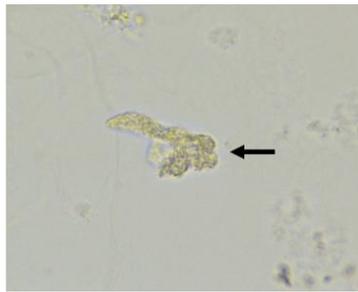

設問3 写真B S染色 400倍



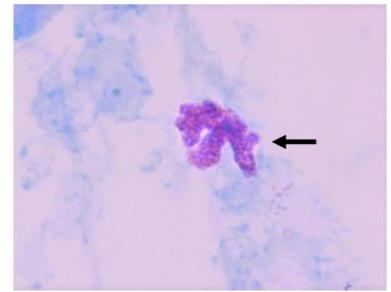

設問4 写真A S染色 400倍



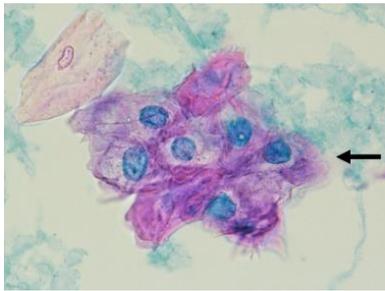

設問4 写真B S染色 400倍



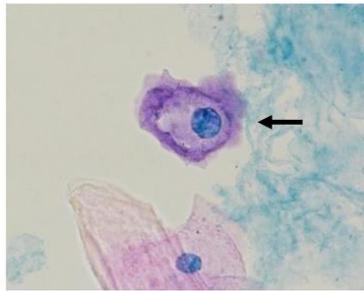

設問5 写真A 無染色 400倍



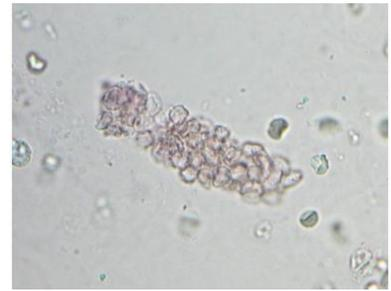

設問5 写真B S染色 400倍



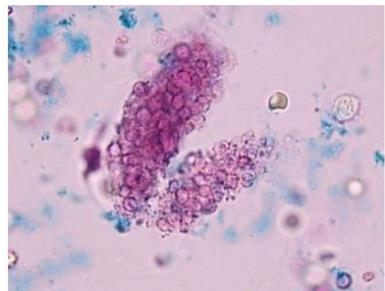

設問6 S染色 400倍



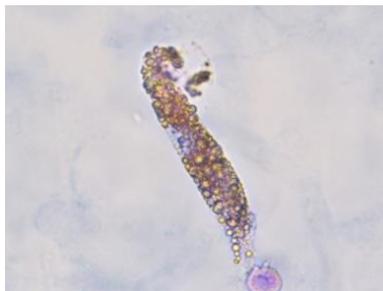

設問7 無染色 400倍



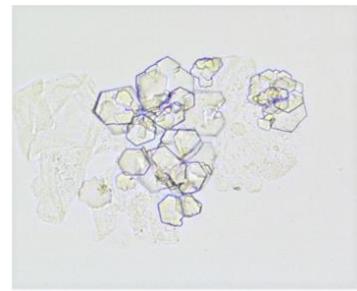

設問8 無染色 400倍



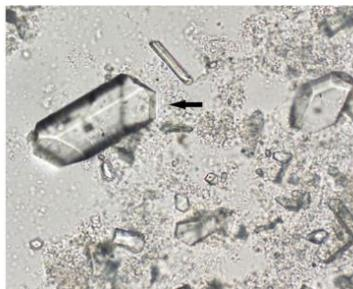

設問9、10 サムソン染色 400倍



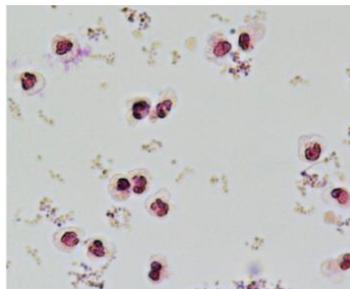

設問11 虫体全体図



# 一般検査部門 フォトグラフ

---

設問 11 拡大図



# 生理検査部門 フォトグラフ

設問 2 静止画 1



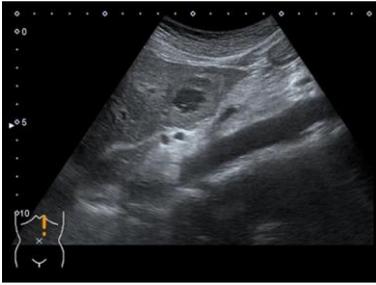

腹部・表在超音波検査

設問 3 静止画 2-1



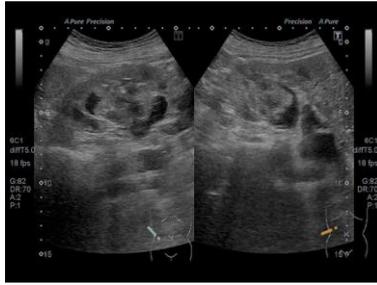

腹部・表在超音波検査

設問 3 静止画 2-2



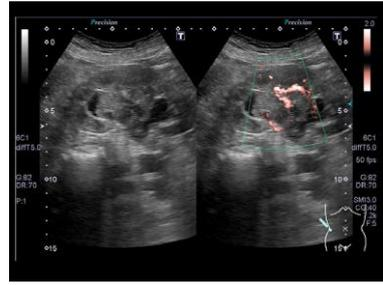

腹部・表在超音波検査

設問 4 静止画 3-1



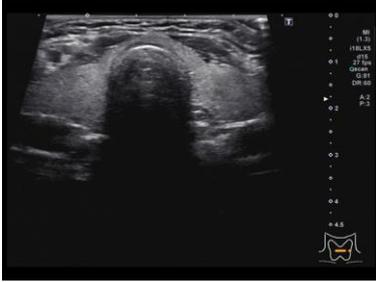

腹部・表在超音波検査

設問 4 静止画 3-2



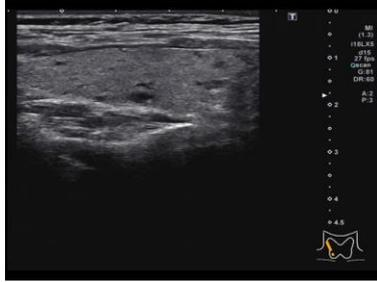

腹部・表在超音波検査

設問 4 静止画 3-3



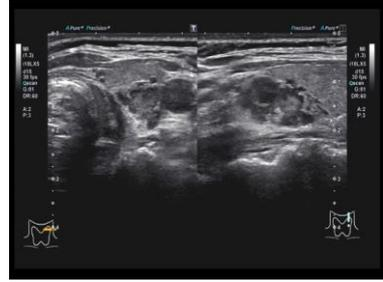

腹部・表在超音波検査

設問 4 静止画 3-4



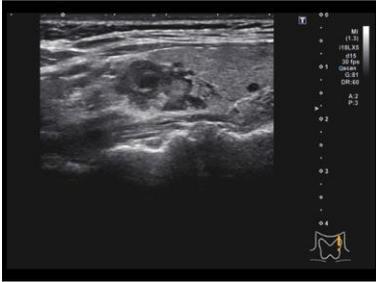

腹部・表在超音波検査

設問 4 静止画 3-5



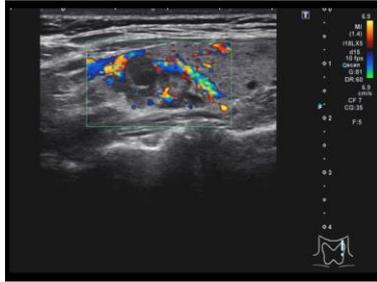

腹部・表在超音波検査

設問 5 静止画 4



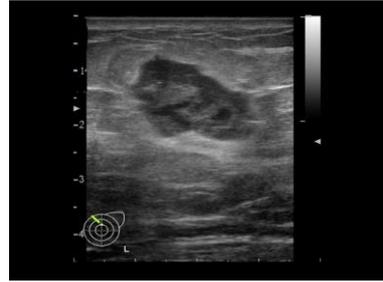

腹部・表在超音波検査

設問 3 静止画 1



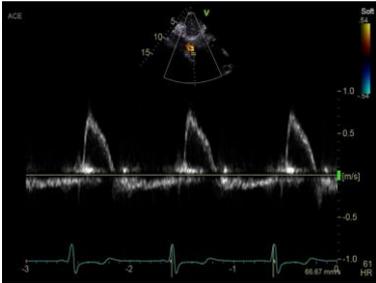

心臓・血管超音波検査

設問 5 静止画 2



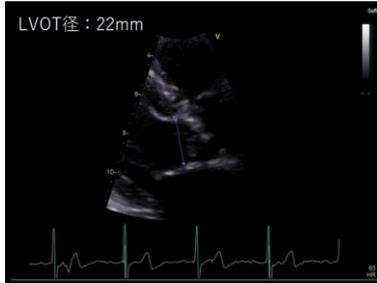

心臓・血管超音波検査

設問 5 静止画 3



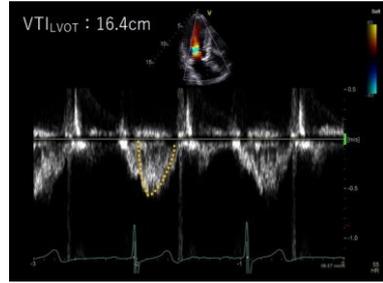

心臓・血管超音波検査

設問 5 静止画 4



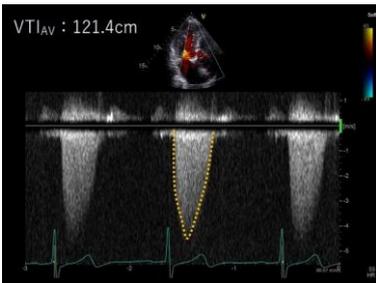

心臓・血管超音波検査

# 微生物検査部門 フォトグラフ

フォト1-A 培地に発育した集落



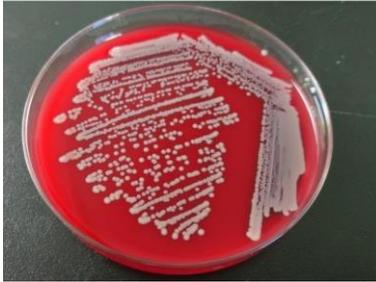

フォト1-B 薬剤感受性検査結果



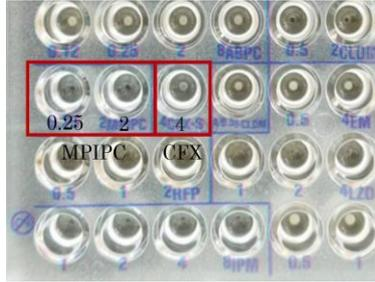

フォト2-A グラム染色 ×1,000倍



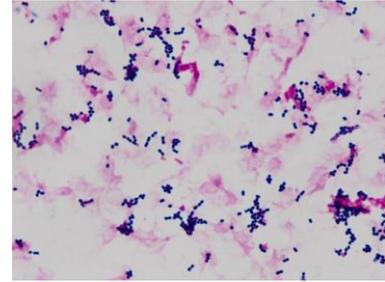

フォト2-B 培地に発育した集落



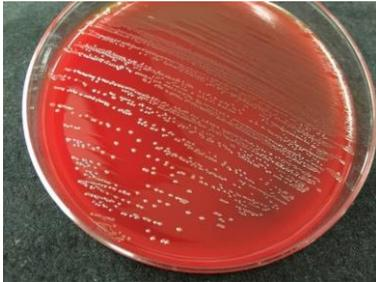

フォト2-C 集落を拭った綿棒



フォト3-A グラム染色 ×1,000倍



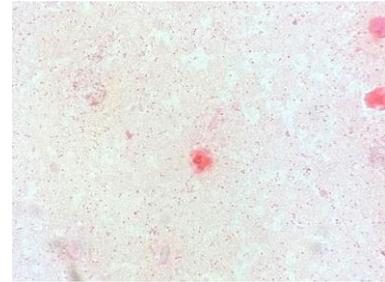

フォト3-B 培地に発育した集落



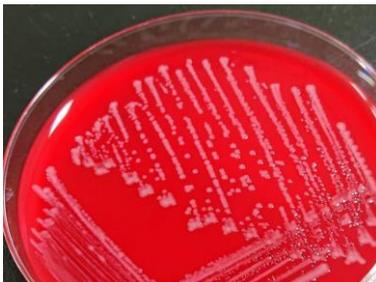

フォト3-C 培地に発育した集落



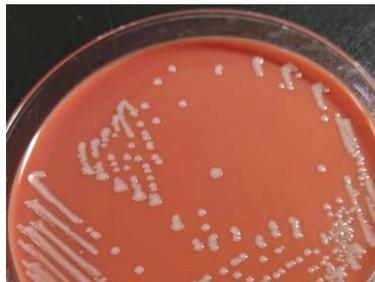

フォト4-A 培地に発育した集落



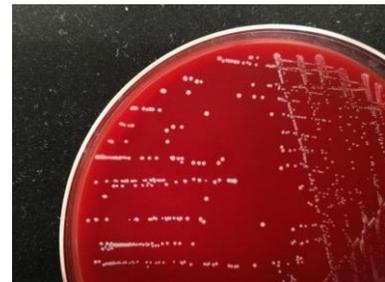

フォト4-B グラム染色 ×1,000倍



フォト5-A グラム染色 ×1,000倍



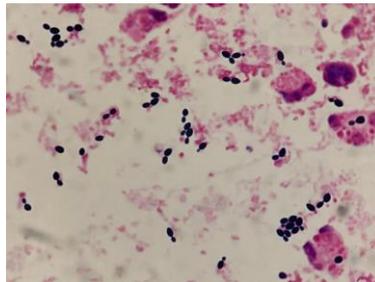

フォト5-B 培地に発育した集落



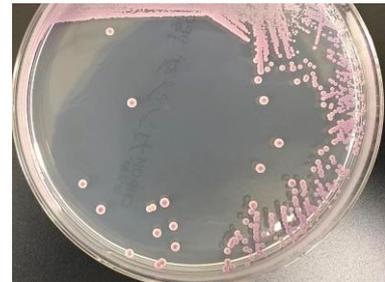

フォト6 KOH法 ×100倍



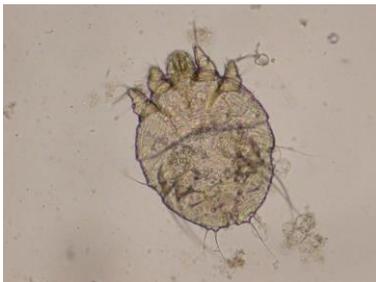

フォト7-A 培地に発育した集落



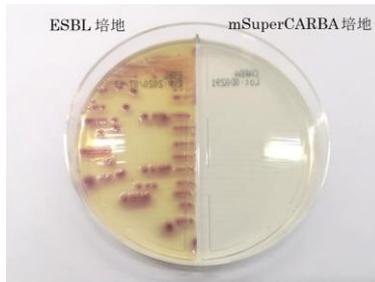

フォト7-B CVA/BA 阻害試験



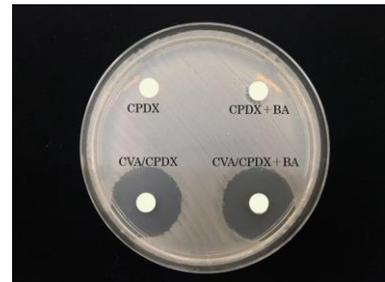

# 微生物検査部門 フォトグラフ

フォト8-A 培地に発育した集落



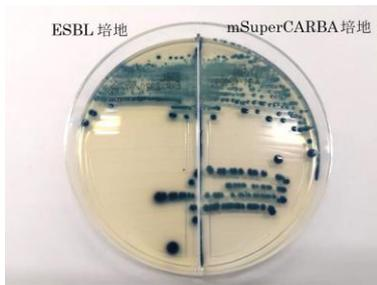

フォト8-B SMA 試験



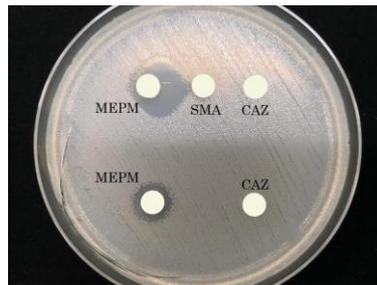

フォト8-C mCIM



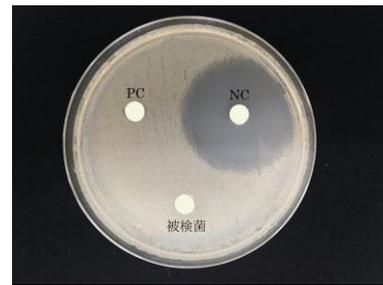

# 細胞検査部門 フォトグラフ

写真 1-1(Papanicolaou 染色)

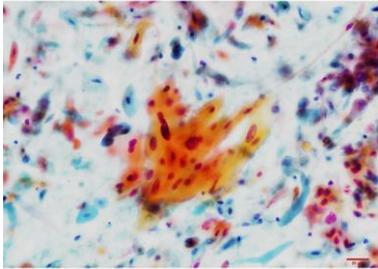

写真 1-2(Papanicolaou 染色)

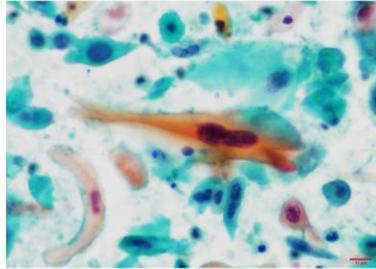

写真 2-1(Papanicolaou 染色)

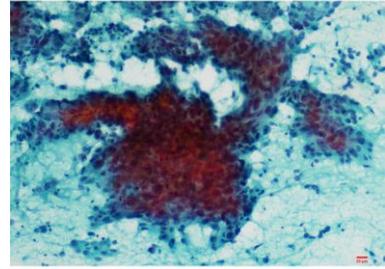

写真 2-2(Papanicolaou 染色)

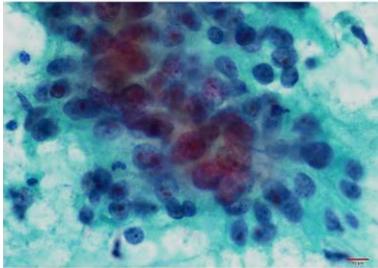

写真 3-1(Papanicolaou 染色)

写真 3-2(Papanicolaou 染色)

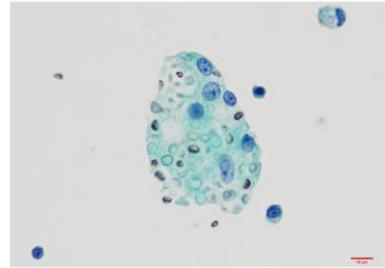

写真 4-1(Papanicolaou 染色)

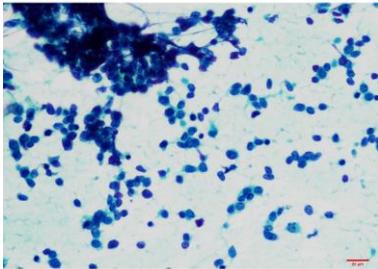

写真 4-2(Papanicolaou 染色)

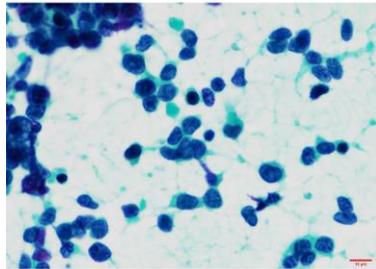

写真 5-1(Papanicolaou 染色)

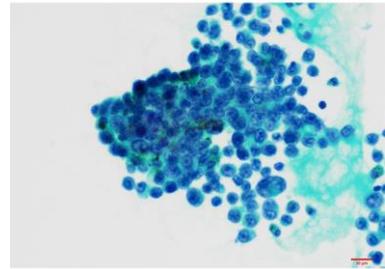

写真 5-2(Papanicolaou 染色)

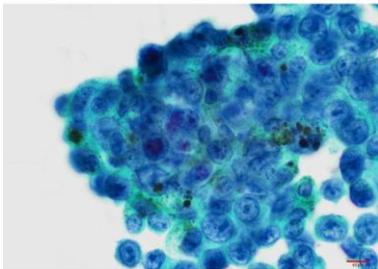

写真 6-1(Papanicolaou 染色)

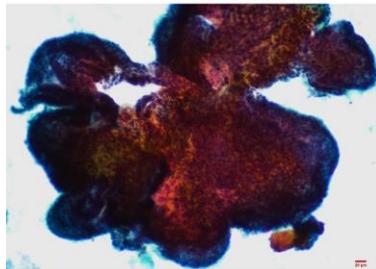

写真 6-2(Papanicolaou 染色)

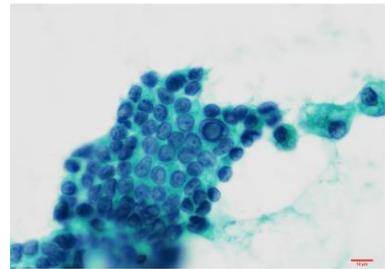

写真 6-3(Papanicolaou 染色)

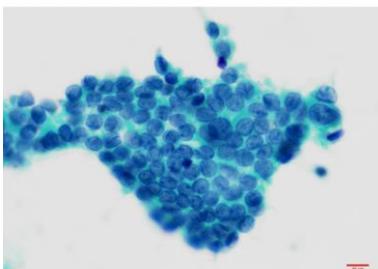

写真 7-1(Papanicolaou 染色)

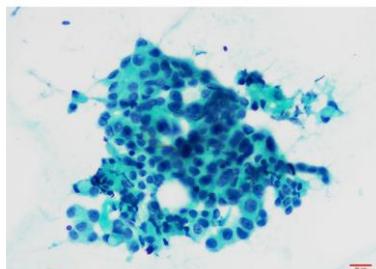

写真 7-2(Papanicolaou 染色)



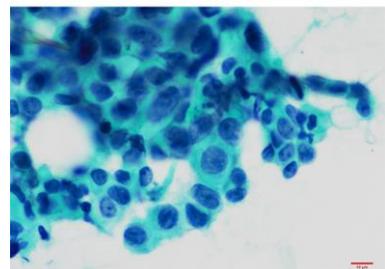

# 細胞検査部門 フォトグラフ

---

写真 8-1(Papanicolaou 染色)

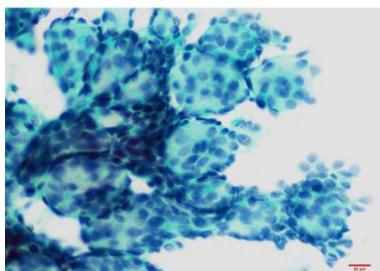

写真 8-2(Papanicolaou 染色)

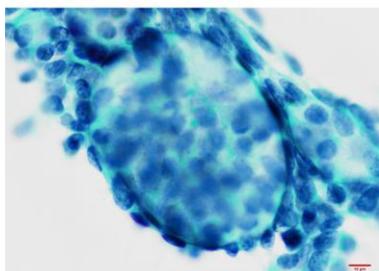

写真 8-3(May-Grünwald-Giemsa 染色)

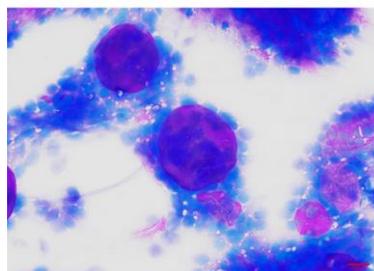

写真 9-1(Papanicolaou 染色)

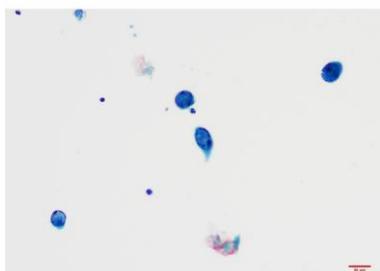

写真 9-2(Papanicolaou 染色)

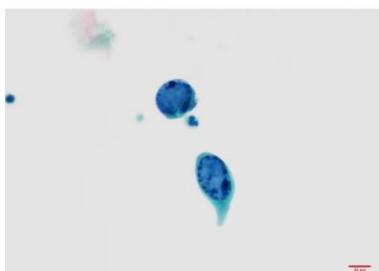

写真 10-1(Papanicolaou 染色)

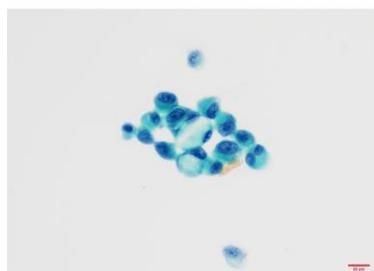

写真 10-2(Papanicolaou 染色)



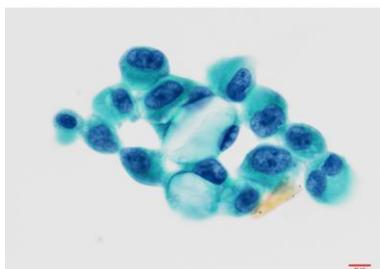

# 病理検査部門 フォトグラフ

設問 1



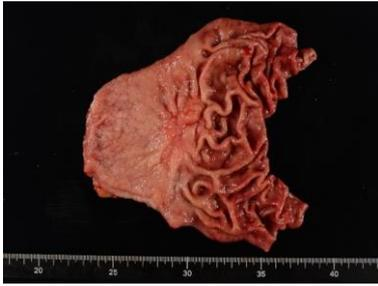

設問 2



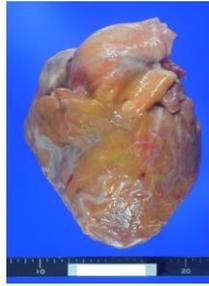

設問 3 A 対物×10



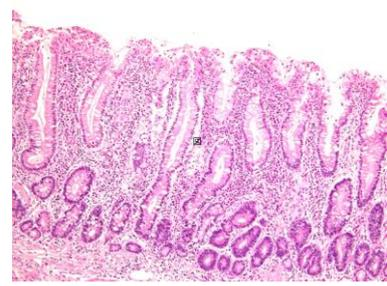

設問 3 B 対物×10



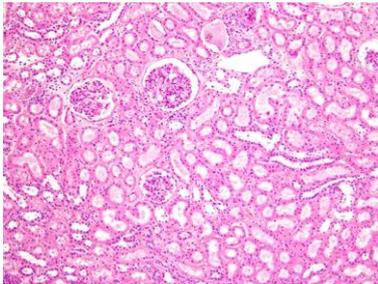

設問 3 C 対物×10



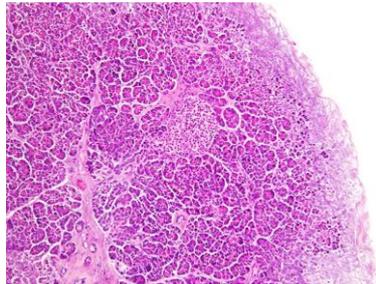

設問 3 D 対物×10



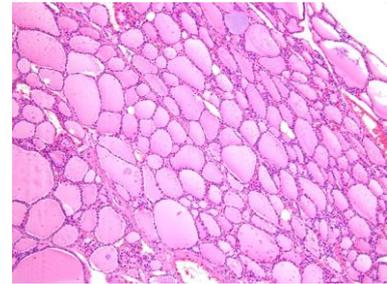

設問 3 E 対物×10



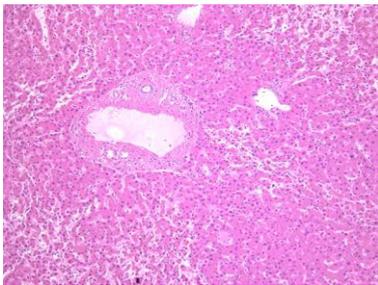

設問 4 パラフィンブロック



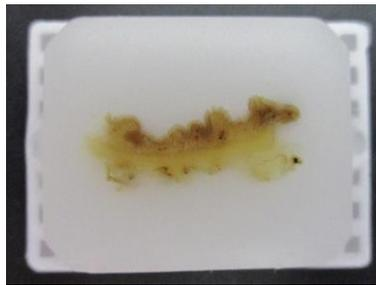

設問 4 H.E 染色 ルーペ像



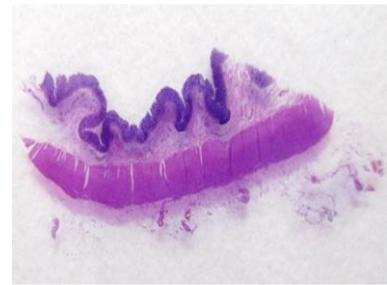

設問 4 H.E 染色 対物×4



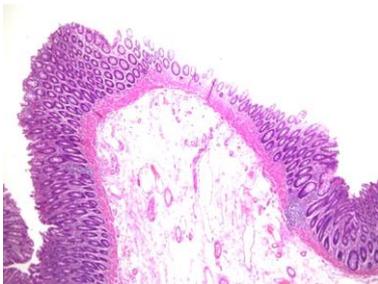

設問 5 H.E 染色 対物×40



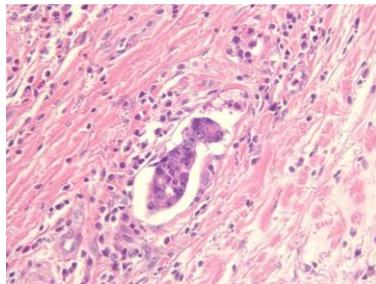

設問 6 A 対物×10



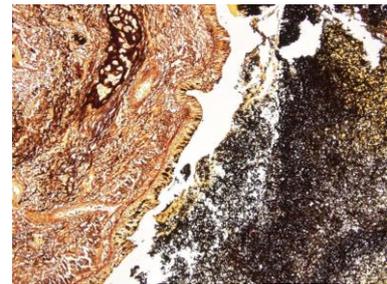

設問 6 A 対物×40



設問 6 B 対物×10

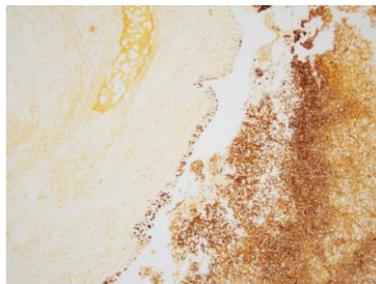

設問 6 B 対物×40

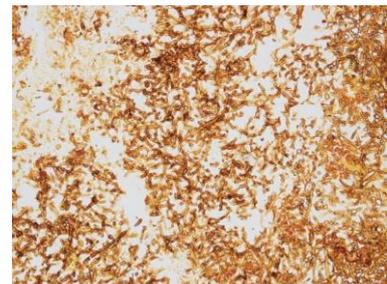

# 病理検査部門 フォトグラフ

設問 6 C 対物×10



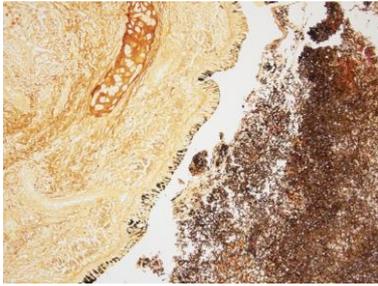

設問 6 C 対物×40



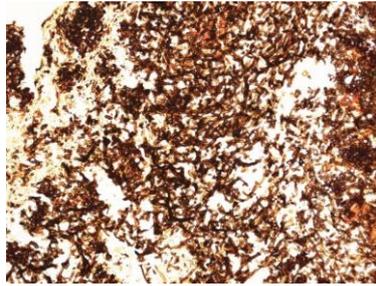

設問 6 D 対物×10



設問 6 D 対物×40



設問 6 E 対物×10



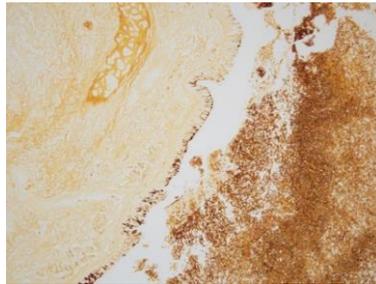

設問 6 E 対物×40



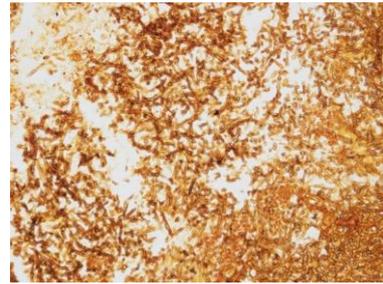

設問 7 H.E 染色 対物×10



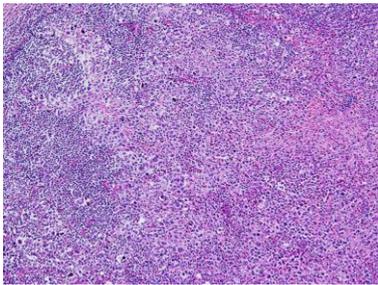

設問 7 H.E 染色 対物×40



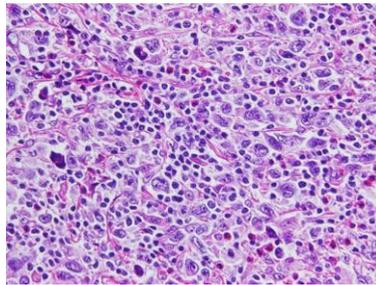

設問 7 CD3 対物×40



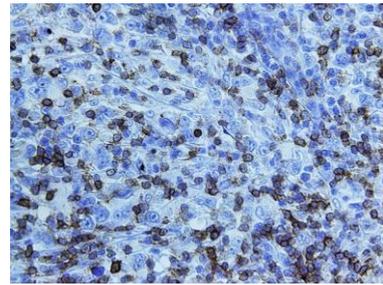

設問 7 CD20 対物×40



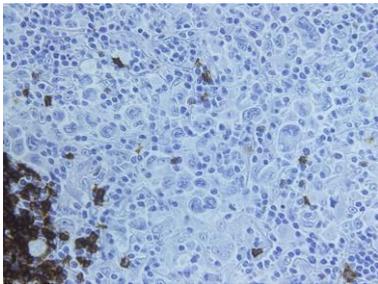

設問 7 ALK 対物×40



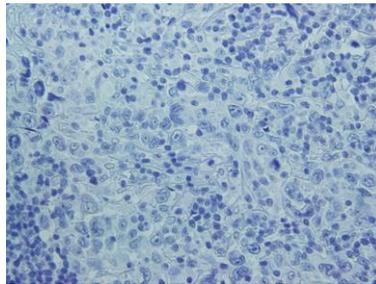

設問 7 Cyclin D1 対物×40



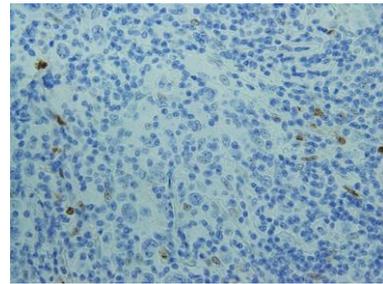

設問 7 CD30 対物×40



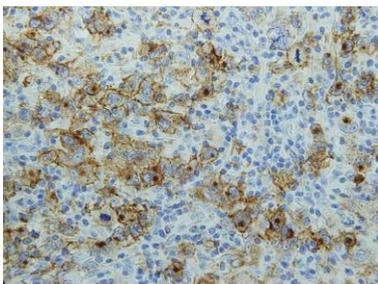

設問 7 CD15 対物×40



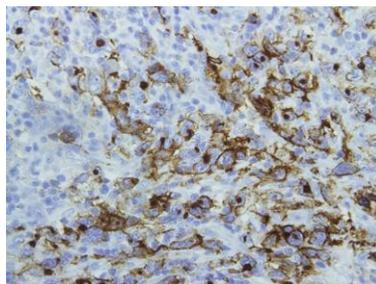

設問 7 CD10 対物×40

